



PATIENT

Goldie Nadeau

SPECIES

Canine

BREED

Beagle

SEX

Female Spayed

AGE

10 years

WEIGHT

30lbs

INTERPRETED BY

Maggie Machen
Lamy, DVM
DACVIM (Cardiology)

IMAGING PERFORMED BY

Pamela Harrigan,
RDCS

HOSPITAL NAME

Wood River Animal
Hospital

REFERRING VET

Dr. Fischer

INVOICE

22011

DATE

11/12/21

PRESENTING CLINICAL SIGNS

History: Recheck echocardiogram. PU/PD- suspect Cushing's disease. CBC/urinalysis WNL.
-Pertinent previous echo findings (6/15/20 MML): LA 2.5cm, LA:Ao 1.56; LV 3.9cm; mild LAE, mild-moderate MR, mild-moderate TR (2.88m/s), early pHTN. BP 125mmHg
-Abnormal PE/Chem/CBC/UA Results: Chem. ALP-1551, Lipase-314.

ECHOCARDIOGRAM FINDINGS

2D, m-mode, color flow and Doppler imaging is available.

Left ventricle: The LV diameter is borderline increased with adequate myocardial function. LV wall thicknesses are normal.

Left atrium: The left atrium is moderately dilated.

Mitral valve: The mitral valve is diffusely thickened with mild prolapse into the left atrial lumen. Moderate eccentric mitral regurgitation with a normal velocity.

Aortic valve/Aorta: The aortic valve is normal in morphology and mobility. Normal aortic outflow velocity; laminar flow. No aortic insufficiency.

Right ventricle: Normal right ventricular diameter and morphology indicating no overt evidence of pulmonary arterial hypertension.

Right atrium: Normal RA dimension.

Tricuspid valve: The tricuspid valve appears mildly thickened with mild septal prolapse and mild to moderate tricuspid regurgitation. Normal velocity.

Pulmonary valve/Pulmonary artery: The pulmonic valve is normal in morphology and mobility. Trace pulmonic insufficiency. Normal RVOT velocity; laminar flow.

Pericardium/other: No pericardial or pleural effusion noted. No obvious cardiac masses.

Heart rhythm: ECG reveals a sinus rhythm with an average HR of 120bpm.

2-Dimensional Measurements

Ao diam (cm)	1.77
LA diam (cm)	3.3
LA:Ao (Swe)	1.9
IVS thickness (cm)	0.94
LVID diastole (cm)	3.94
PW thickness (cm)	0.96
LVID systole (cm)	2.0
FS (%)	48

Doppler Measurements

PV Vmax (m/s)	1.0
AoV Vmax (m/s)	1.6
MR Vmax (m/s)	5.1
TR Vmax (m/s)	NA
TR PG (mmHg)	NA

INTERPRETATION OF THE FINDINGS

Chronic degenerative valve disease persists with evidence of progression. Previously mild LA dilation is now moderate with an increase in MR quantity. This is concerning for progressive issues going forward, and Pimobendan is warranted at this juncture. In an asymptomatic dog no additional medications are clearly indicated at this time, however close monitoring at home is advised. Prognosis is guarded at this stage (late B2), with risk for spontaneous CHF, development of arrhythmias, LA tear and/or sudden death going forward.

RECOMMENDATIONS

- Institute Pimobendan 0.2-0.3mg/kg PO q12h.
- Omega fatty acid supplementation and mild salt restriction may be of some long-term benefit.



PATIENT

Goldie Nadeau

- Once on Pimobendan for 3-5 days, anesthetic risk is considered mildly elevated. Cardiac protective drug choices (opioid/benzodiazepine premedication, propofol or alfaxalone induction, isoflurane gas) are recommended. Pre-oxygenate for 5-10 minutes prior to induction. Monitor for arrhythmias, hypotension, and hypoxia both intra and post-operatively and intervene as necessary. Mild IV fluid restriction is recommended to avoid fluid overload. Avoid heart rate stimulating drugs such as atropine unless clinically indicated.

SPECIES

Canine

BREED

Beagle

- Monitor for development of a cough, labored breathing, exercise intolerance or collapse episodes. Monitoring of sleeping breathing rates is recommended to screen for CHF at home.

SEX

Female Spayed

PLAN

- Recommend conservative monitoring with a recheck echocardiogram in 6 months, sooner if any development of clinical signs.

AGE

10 years

IMAGES



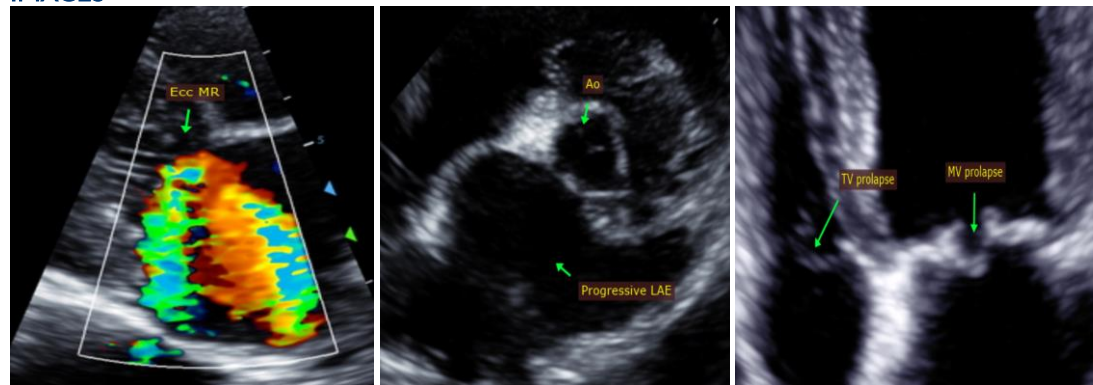

WEIGHT

30lbs

INTERPRETED BY

Maggie Machen
 Lamy, DVM
 DACVIM (Cardiology)

The information and recommendations provided are based on the images presented by the referring veterinarian. No evaluation can be communicated regarding pathology that was not visible in the image/video clips provided.

IMAGING PERFORMED BY

Pamela Harrigan,
 RDCS

Thank you for this referral. This report was generated using transcription software, and minor dictation errors may be present. If the clinical or image interpretation does not parallel your findings or if I can be of any further assistance, please contact me.

HOSPITAL NAME

Wood River Animal
 Hospital

Maggie Machen Lamy, DVM
 Diplomate of the American College of Veterinary Internal Medicine (Cardiology)
 info@sonopath.com

REFERRING VET

Dr. Fischer

INVOICE

22011

DATE

11/12/21